

FIG. 1

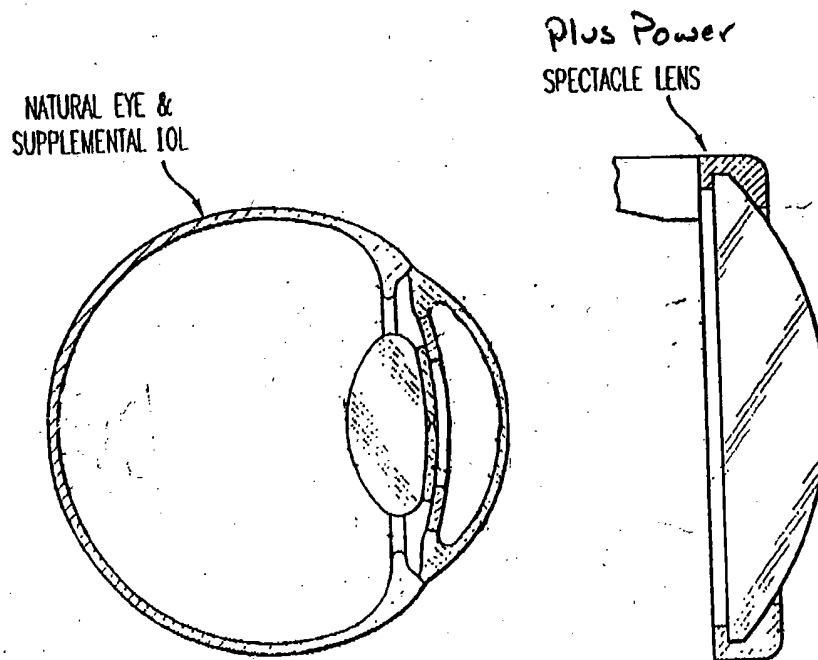

FIG. 2

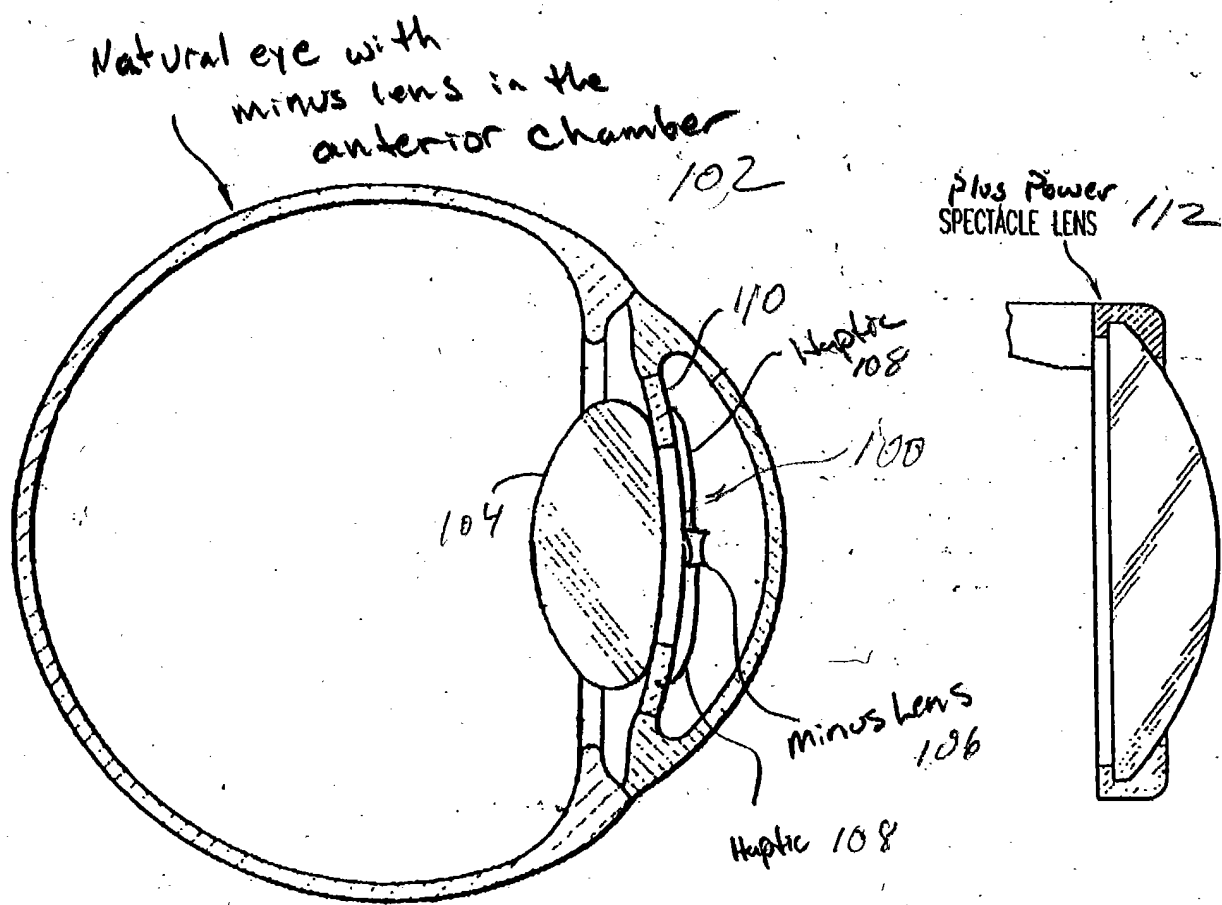

FIG. 3

NATURAL EYE & Minus Lens
in the Posterior Chamber 102

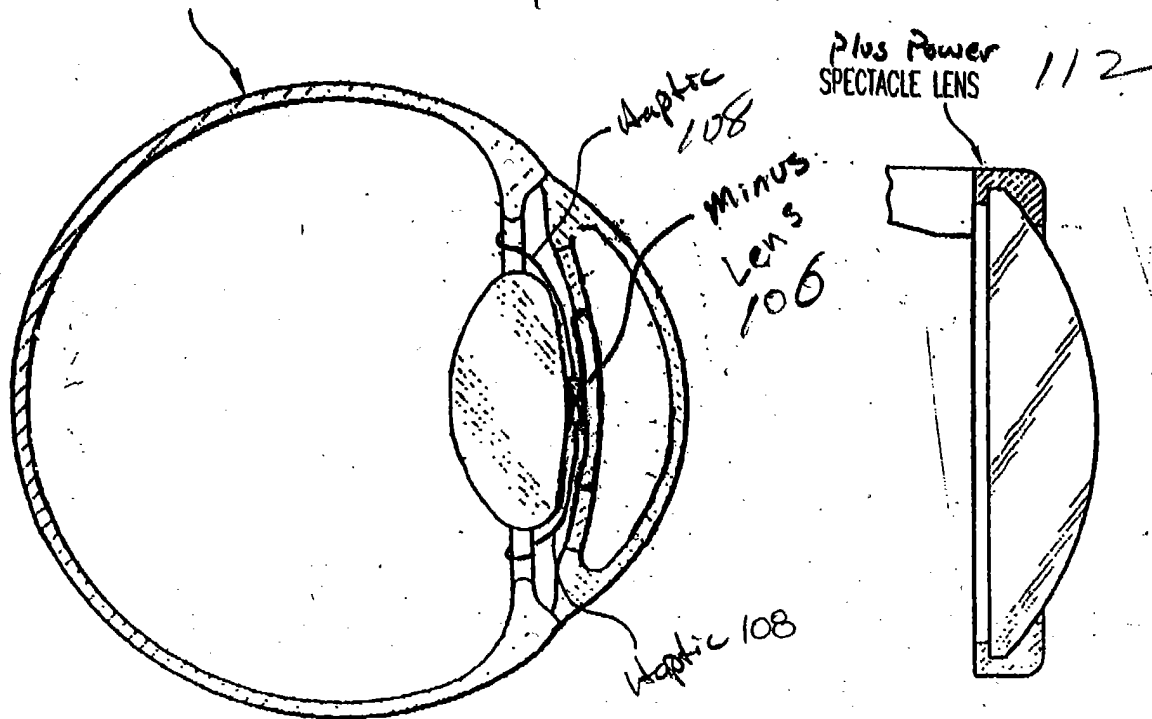

FIG. 4

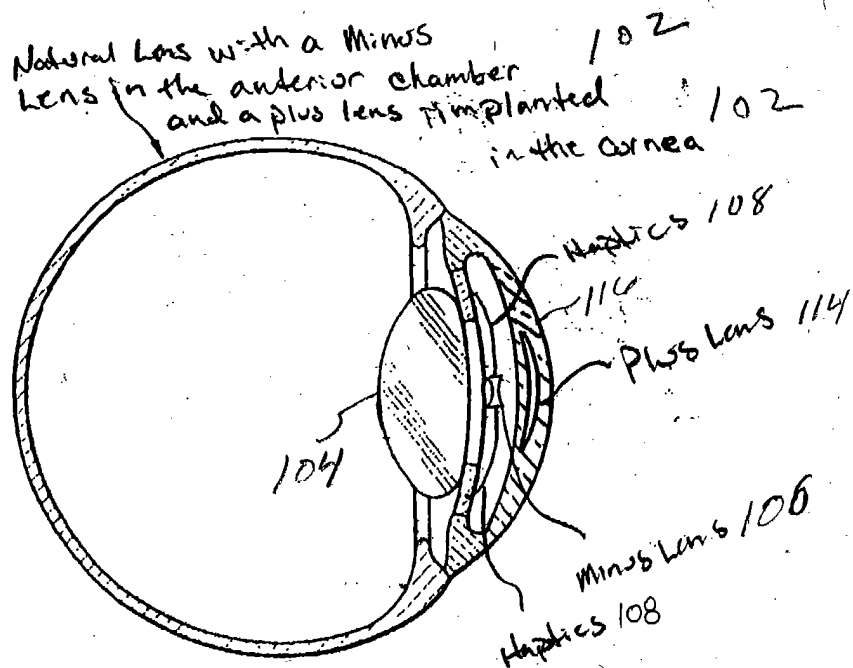

FIG. 5

Natural Lens with a Minus lens in the anterior chamber and a plus lens partially received in the cornea 102

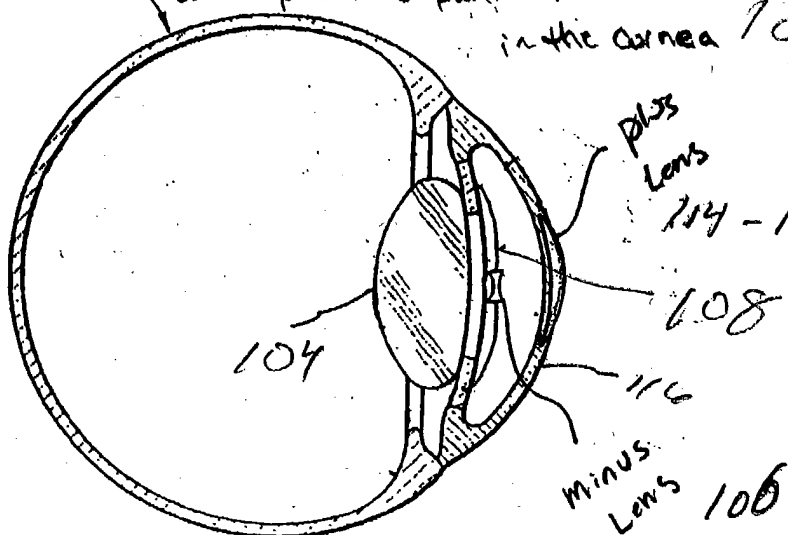

FIG. 6

Natural Lens with a minus Lens implanted in the Cornea

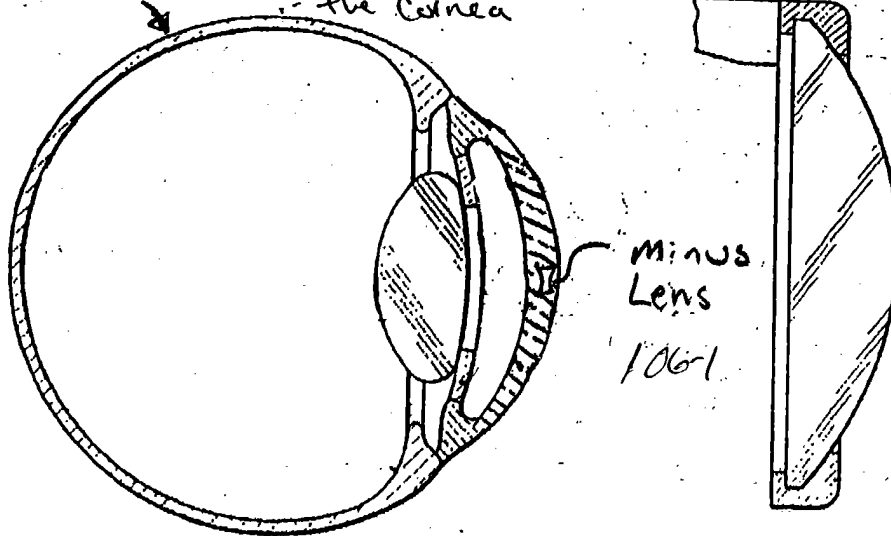

FIG. 7

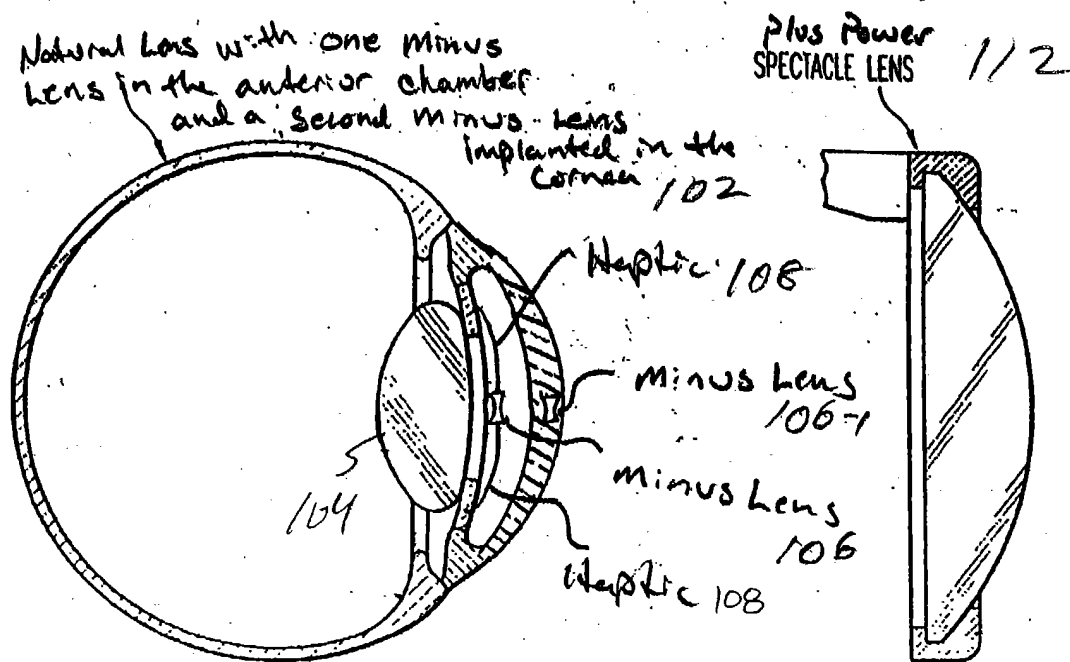

FIG. 8

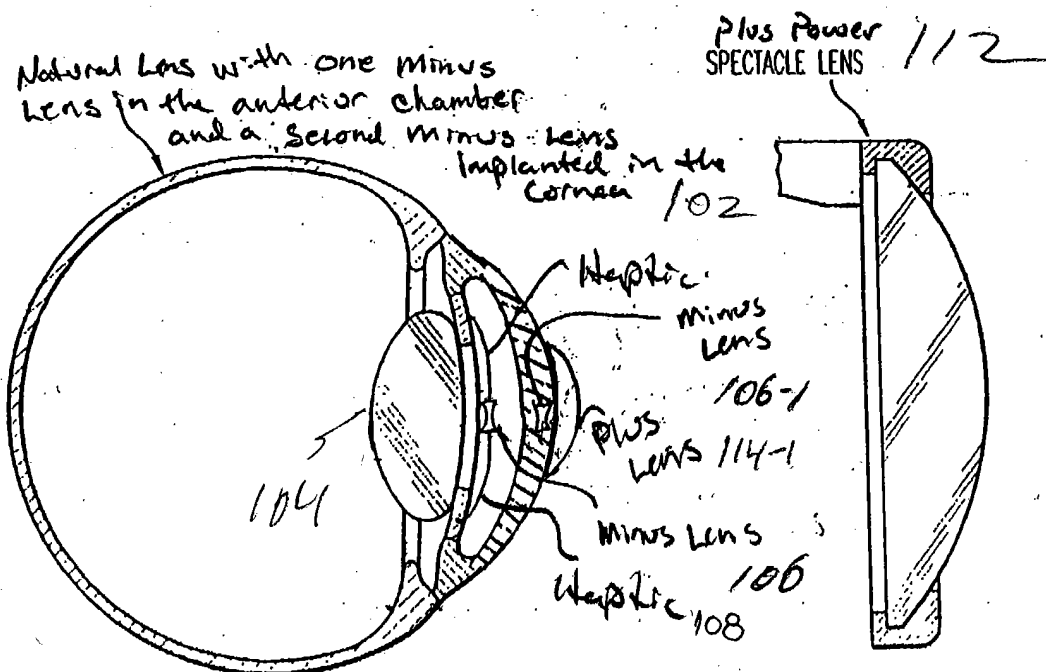

FIG. 9

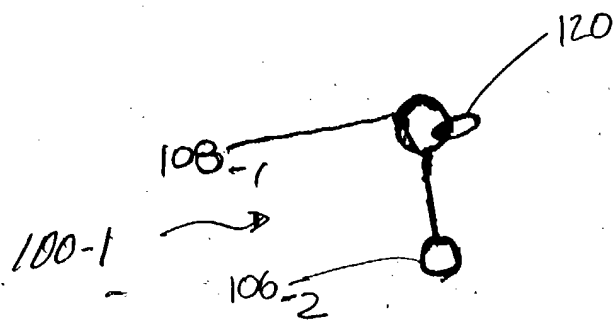

FIG. 10

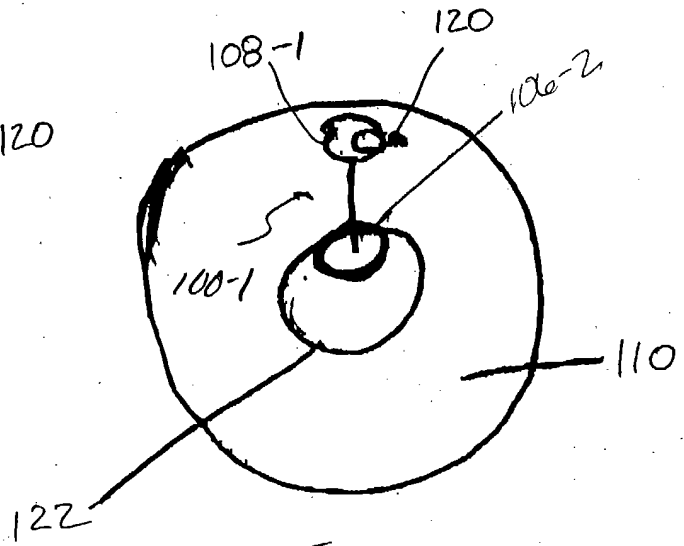

FIG. 11

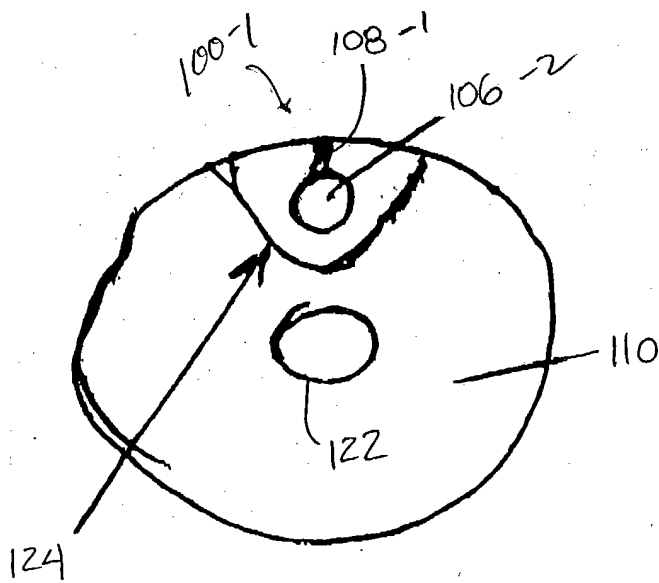

FIG. 12

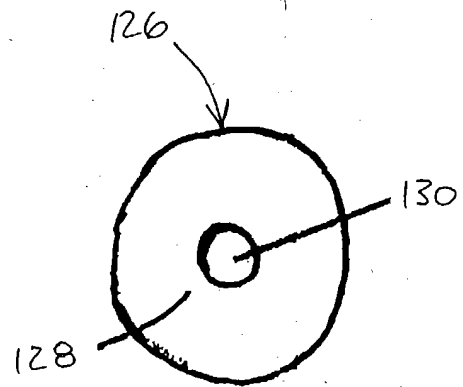

Fig. 13

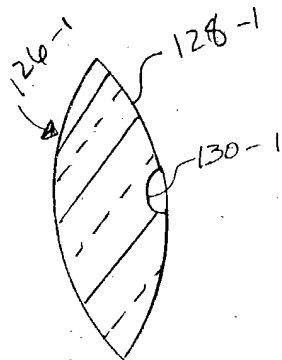

Fig. 14

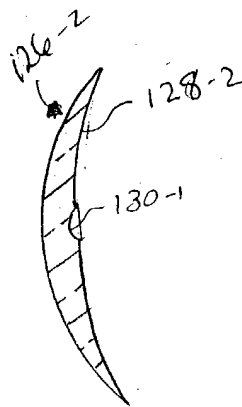

Fig. 15

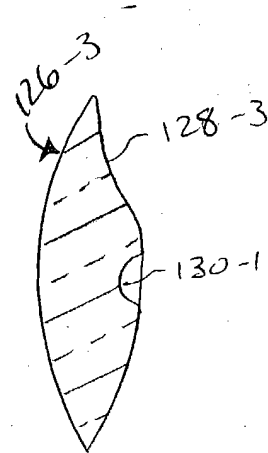

Fig. 16